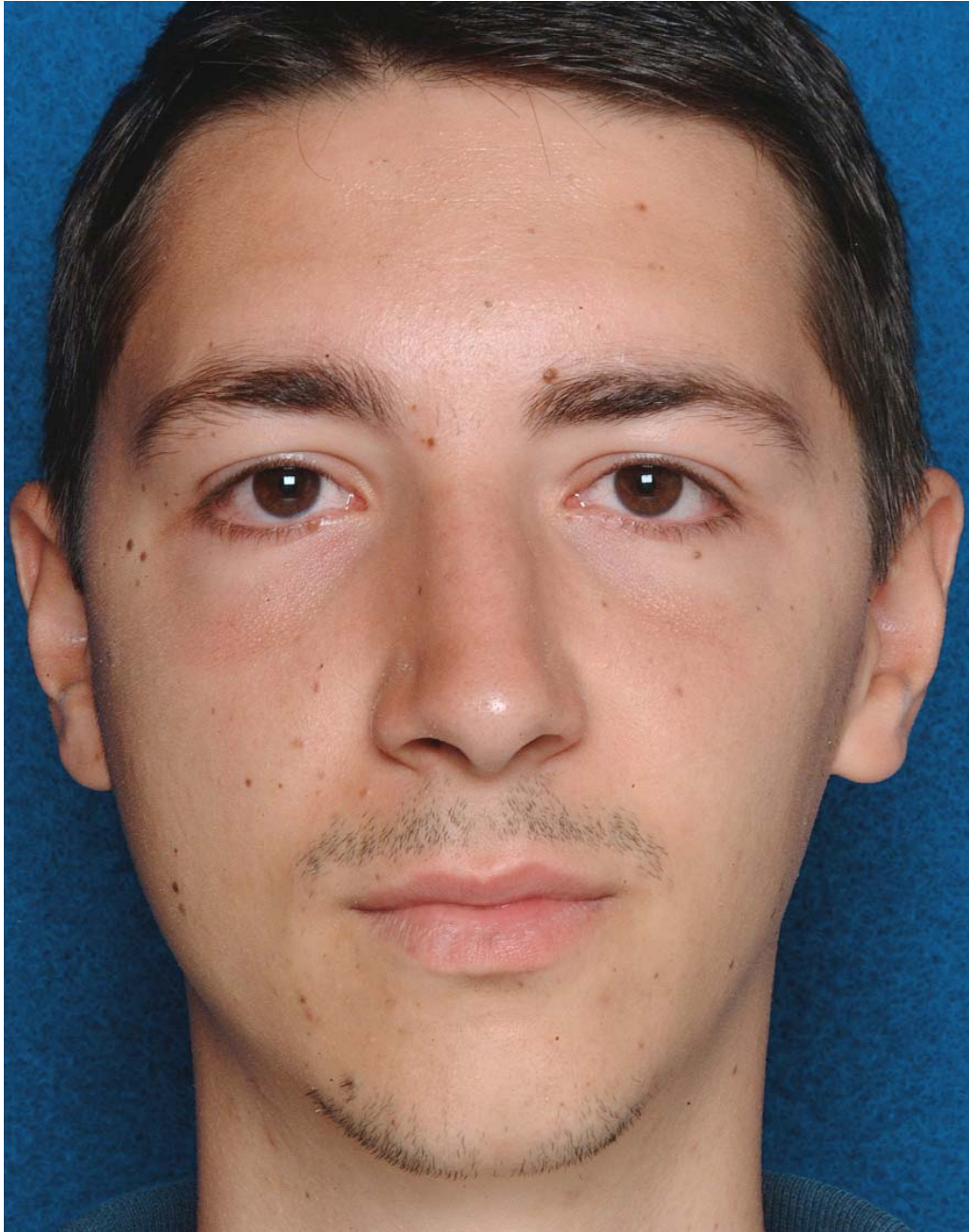
Clinical case n° 4
Fig. 4-01 frontal view



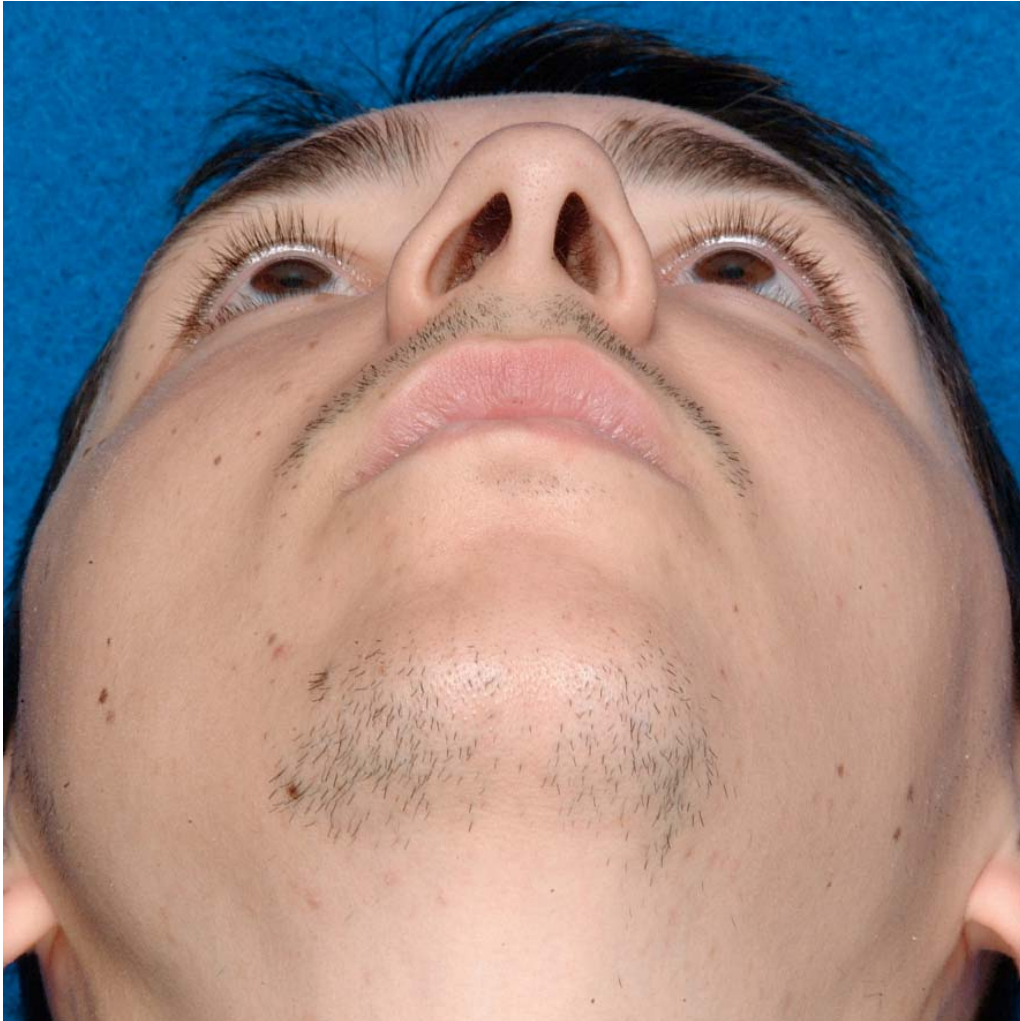

Clinical case n° 4
Fig. 4-02 basal view



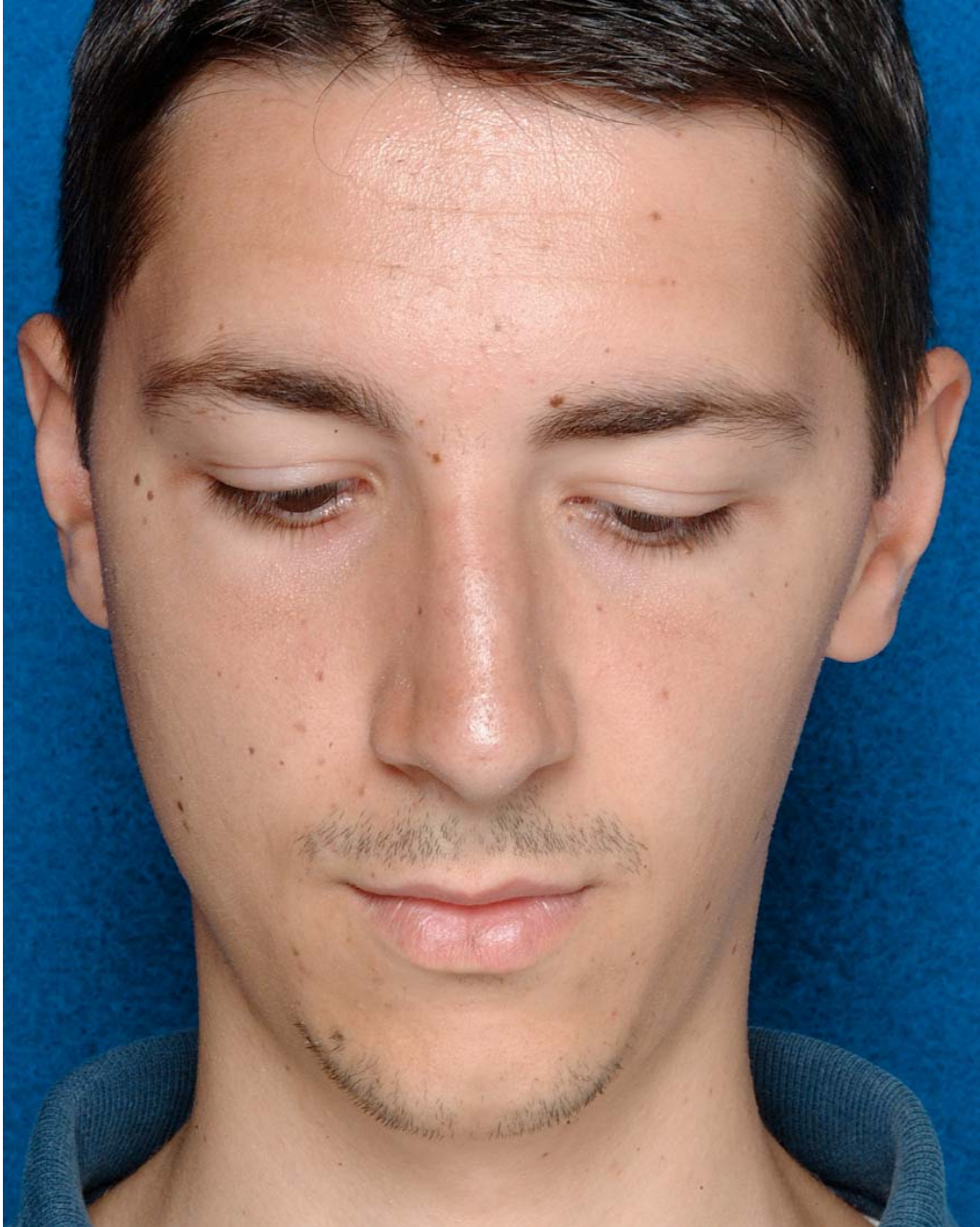

Clinical case n° 4
Fig. 4-03 face down view



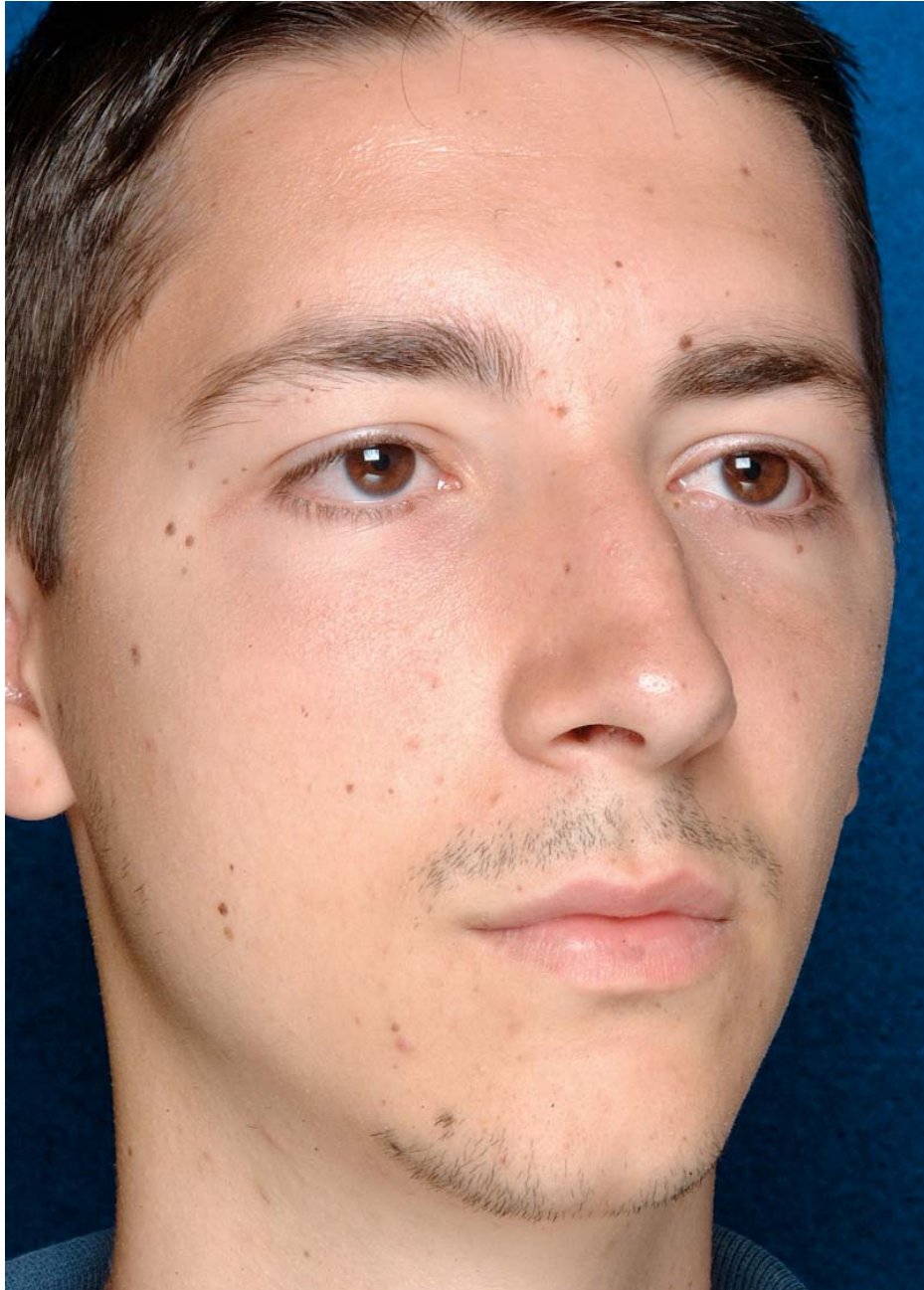

Clinical case n° 4
Fig. 4-04 oblique right view



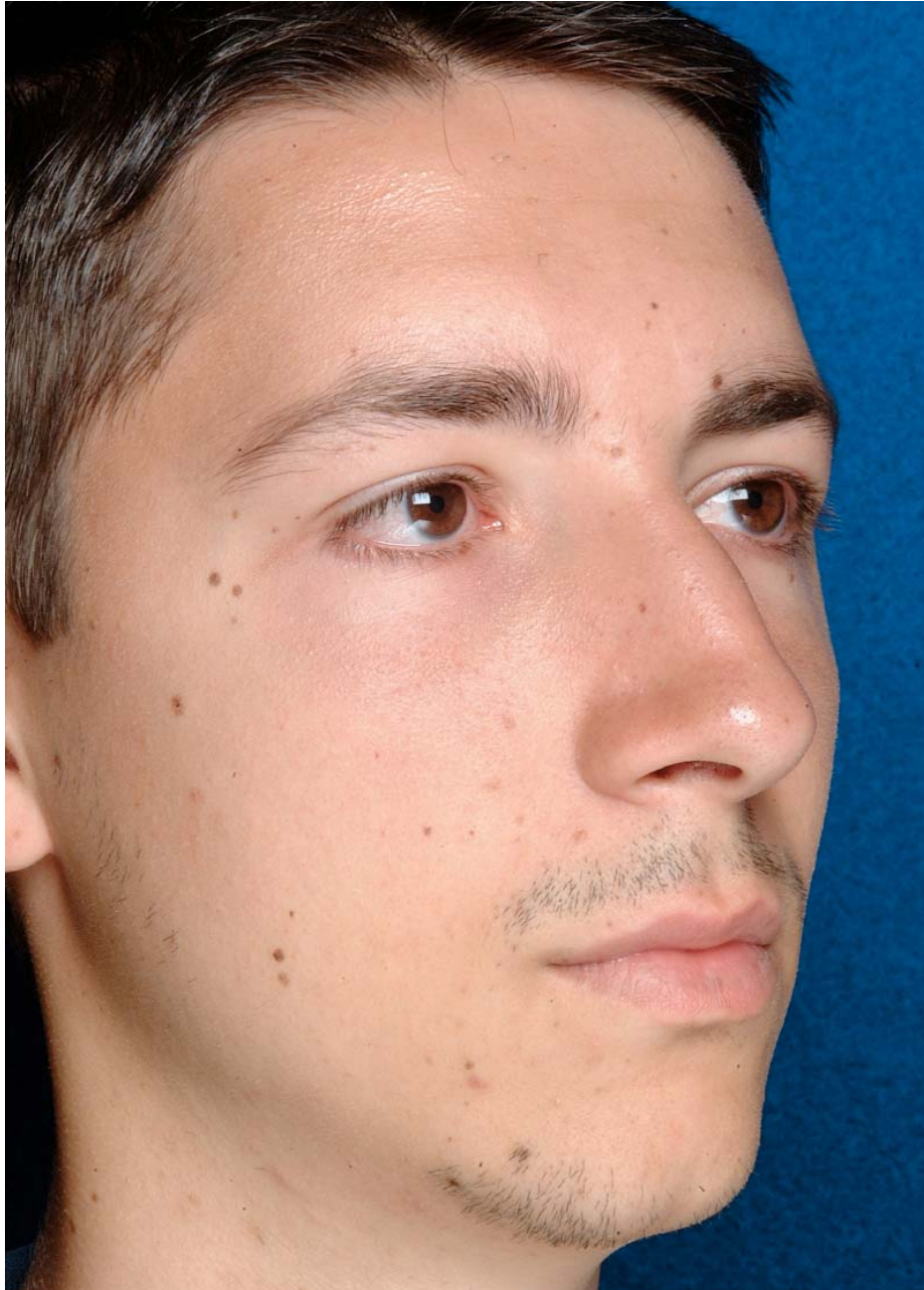

Clinical case n° 4
Fig. 4-05 oblique right view



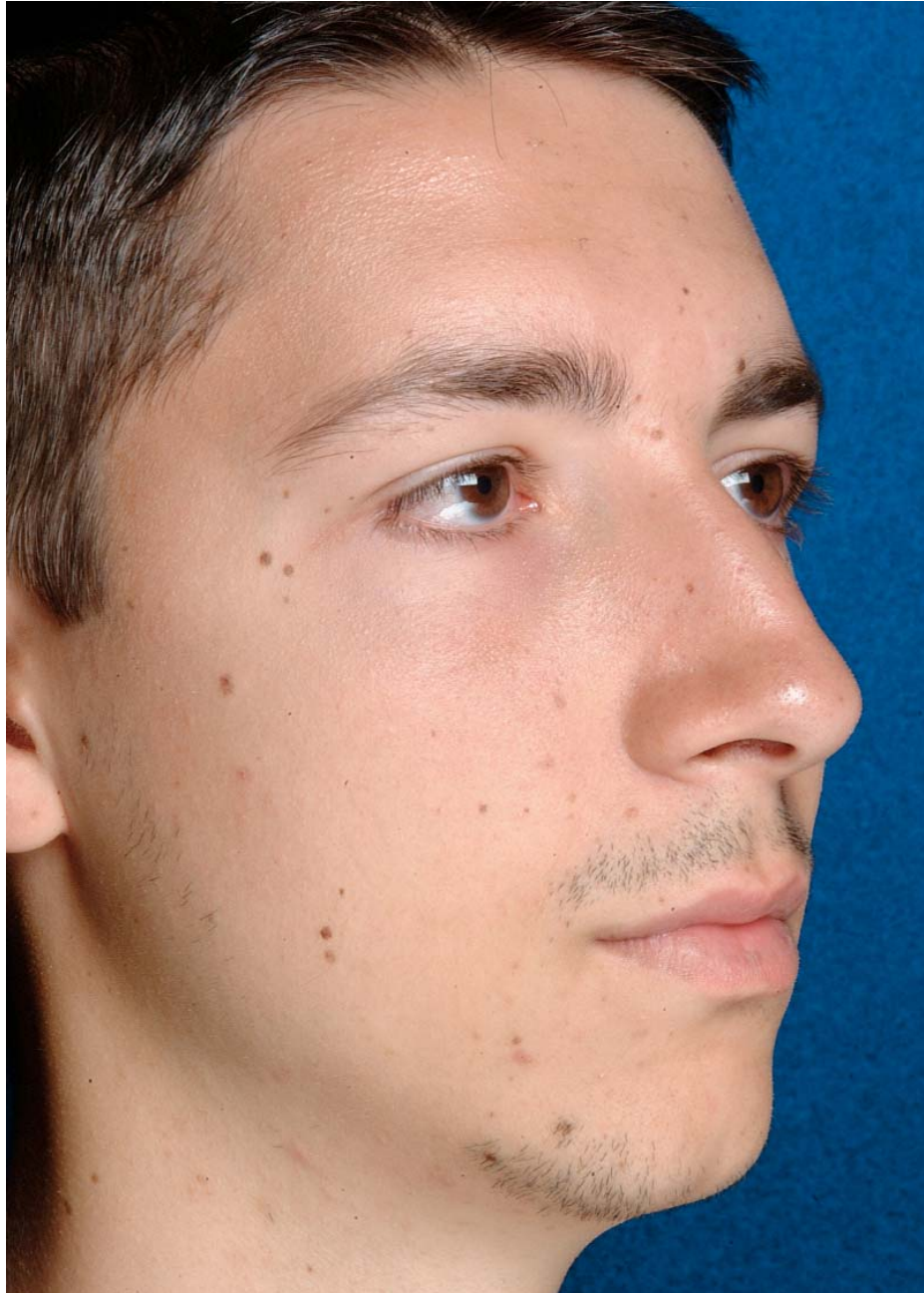

Clinical case n° 4
Fig. 4-06 oblique right view



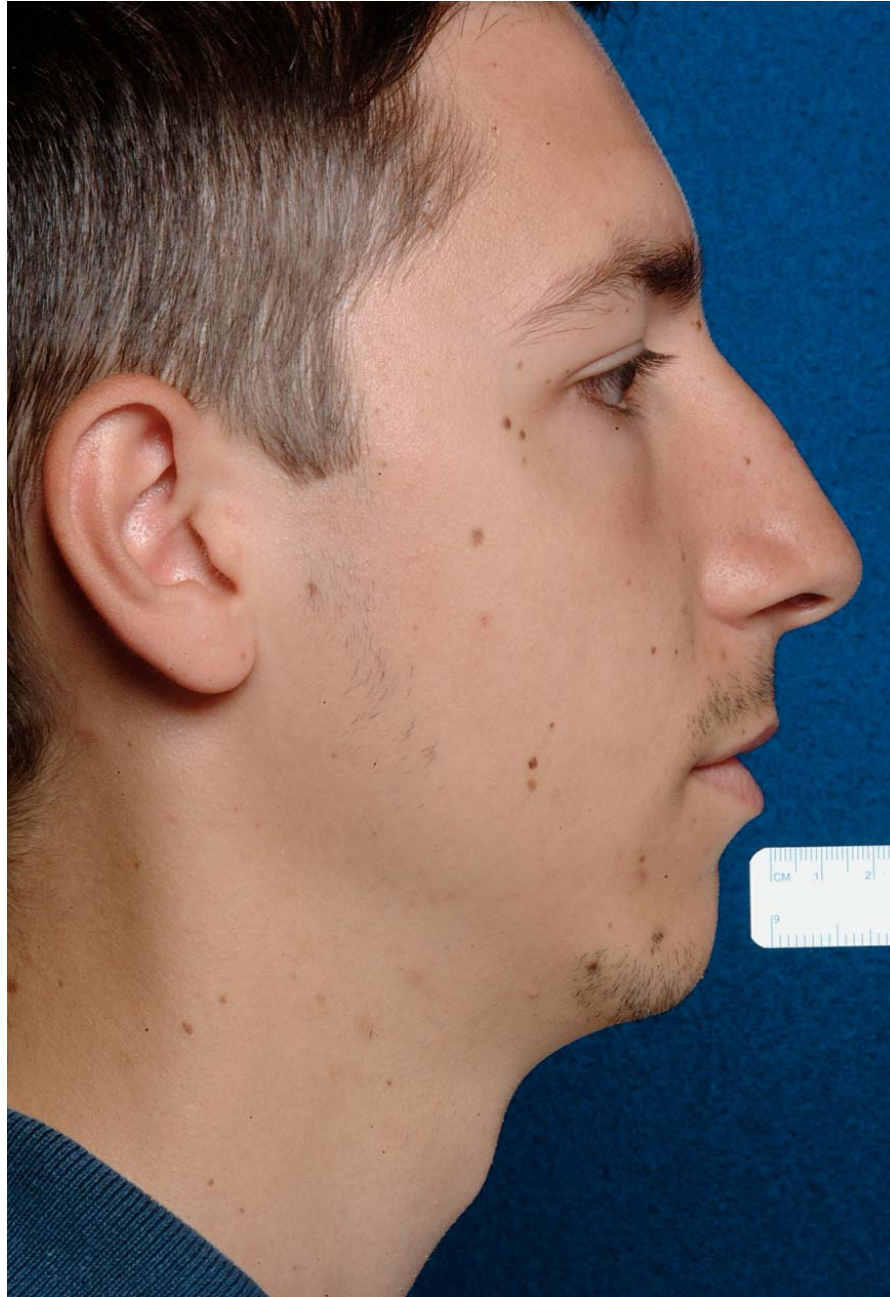

Clinical case n° 4
Fig. 4-07 profile right view



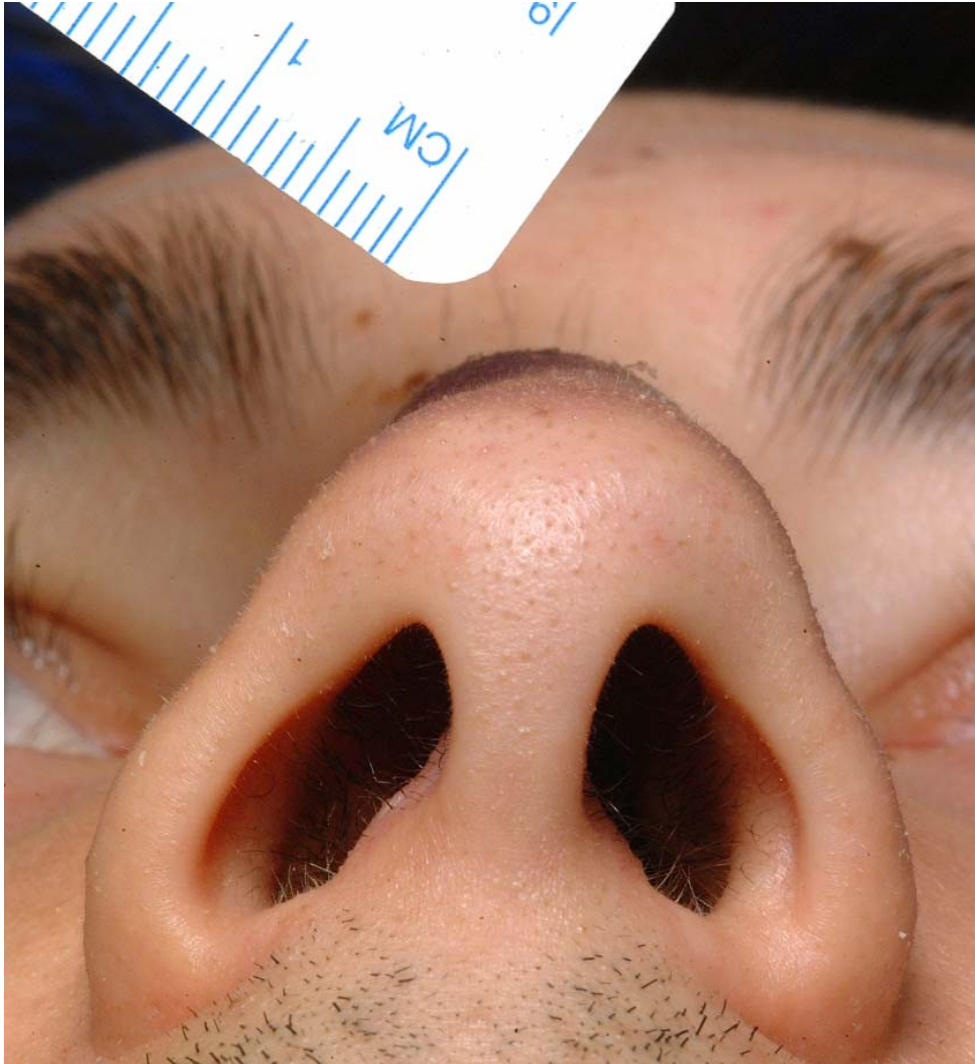

Clinical case n° 4
Fig. 4-08 nasal base



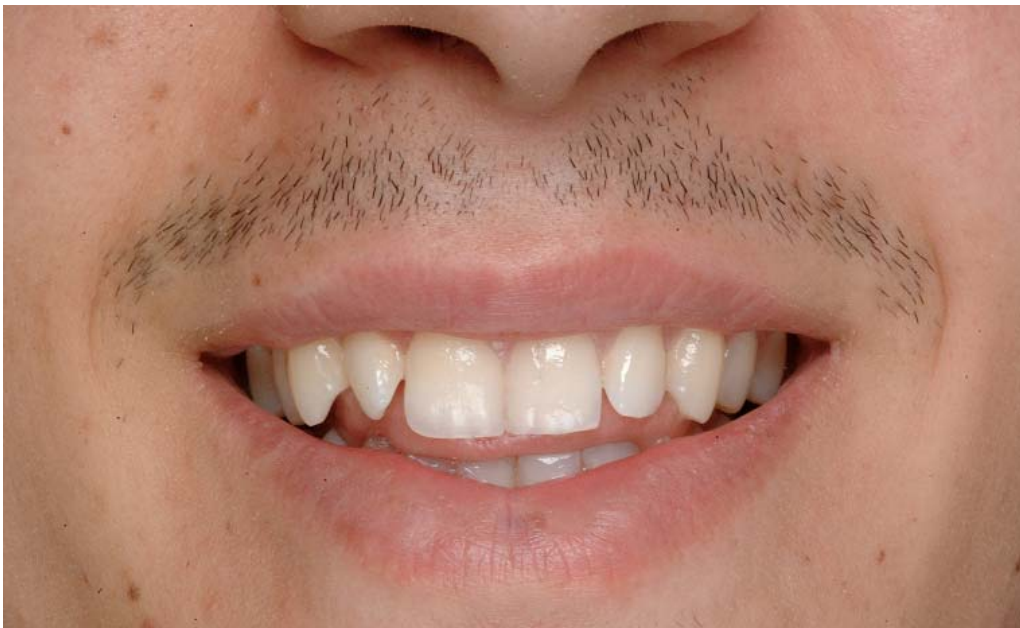

Clinical case n° 4
Fig. 4-09 lips while smiling



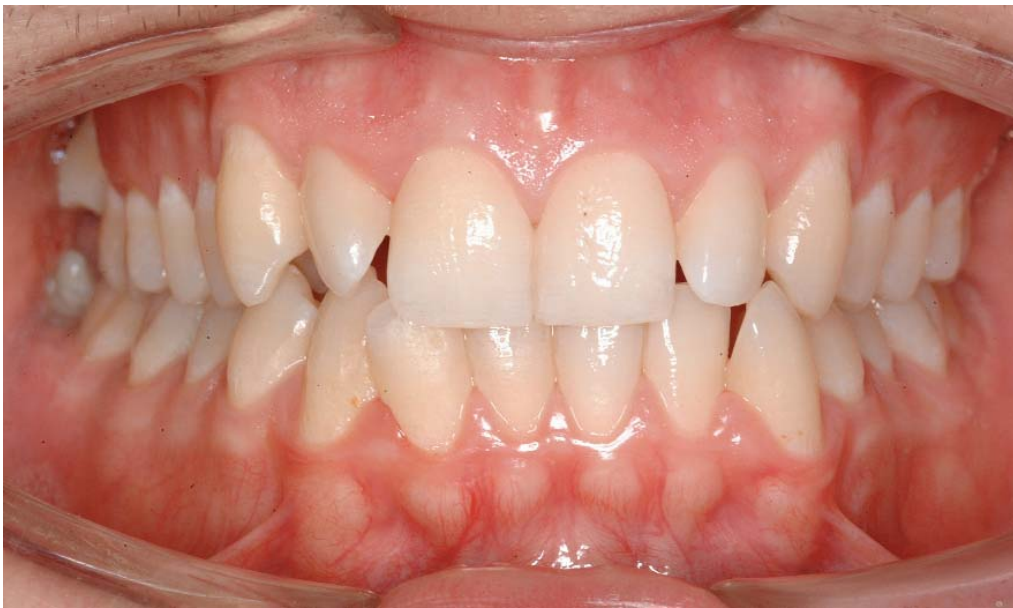

Clinical case n° 4
Fig. 4-10 intraoral



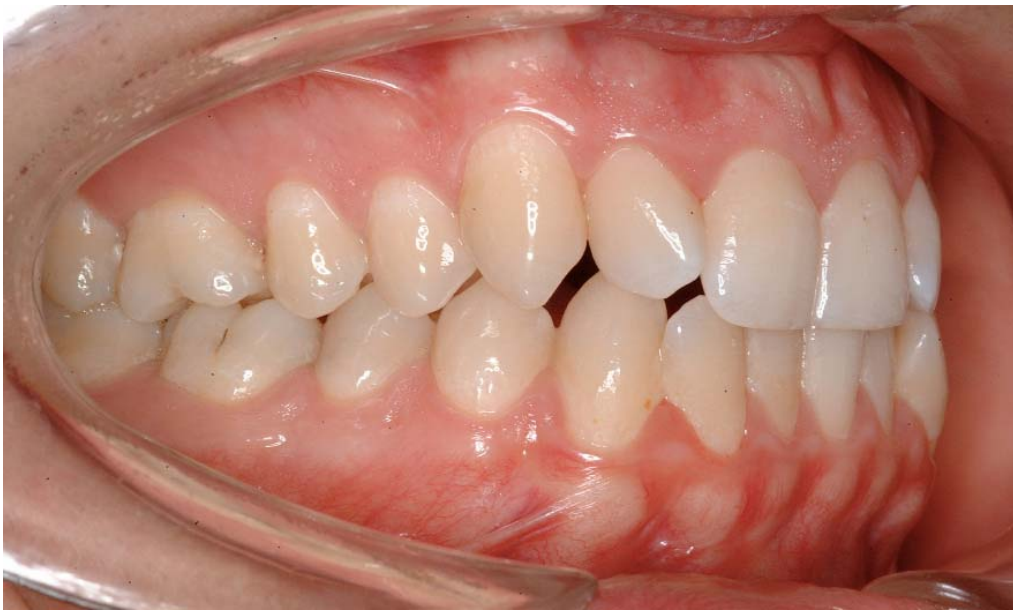

Clinical case n° 4
Fig. 4-11 ntraoral



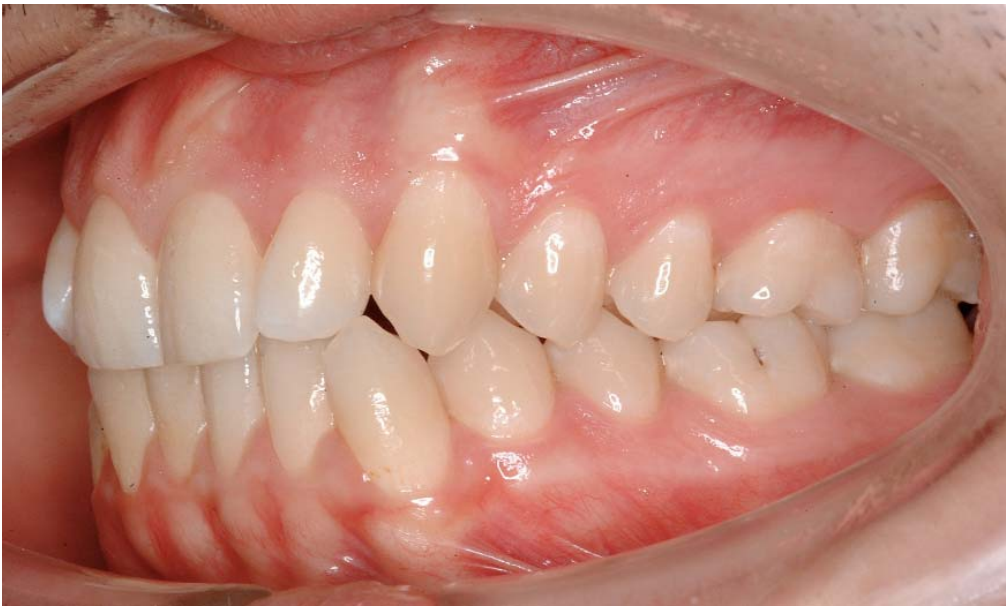

Clinical case n° 4
Fig. 4-12 intraoral